Systemic Lupus Erythematosus with Thrombotic Vasculopathy

Pearls



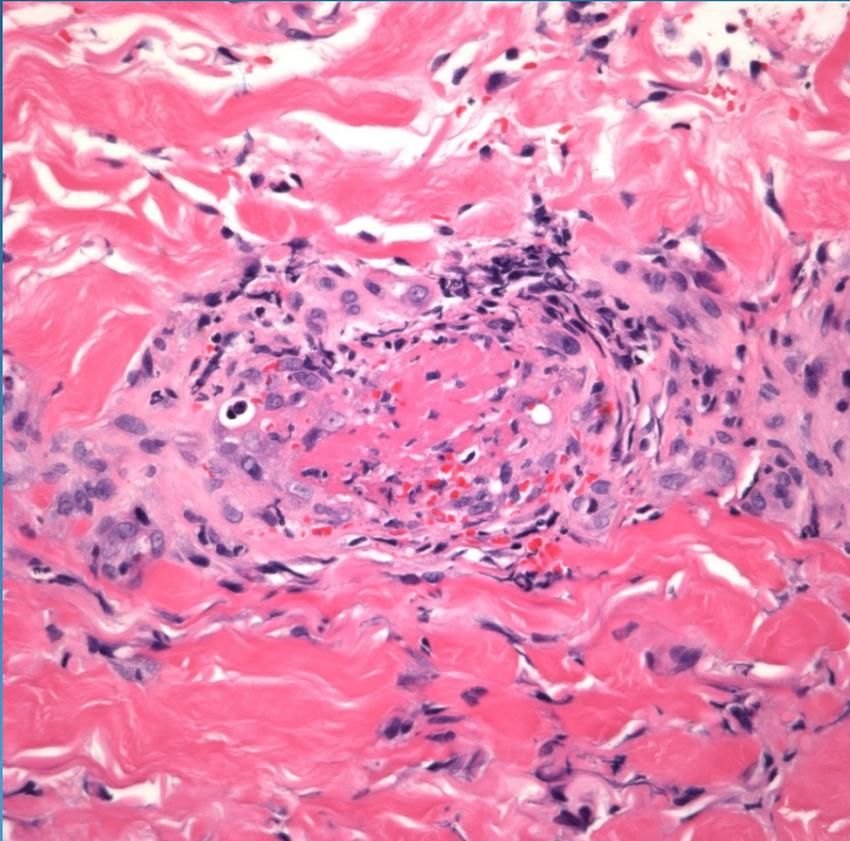

- Look for evidence of a cutaneous infarct with ulceration and extensive necrosis
- Examine vessels away from necrosis and ulcer for evidence of thrombosis
- Coagulation work-up mandatory